

**ORTHOPEDIC FOUNDATION FOR ANIMALS, INC.**

**PATSY**  
*registered name*

**HYBRID**  
*breed*

*film/test/lab #*

**981020041626768**  
*tattoo/microchip/DNA profile*

**2482762**  
*application number*

**09/07/2023**  
*date of report*

**RESULTS:**

Based upon the radiograph submitted, the consensus was that no evidence of elbow dysplasia was recognized.

**NOREG2482762**  
*registration no.*

**F**  
*sex*

**06/04/2021**  
*date of birth*

**26**  
*age at evaluation in months*



A Not-For-Profit Organization

**HY-EL6460F26-C-VPI**  
*O.F.A. NUMBER*

*This number issued with the right to correct or revoke by the Orthopedic Foundation for Animals.*

**NORMAL**

**owner**  
**KRISTINE PROBST**  
**12524 N 300TH ST**  
**WHEELER IL 62479**

OFA eCert



Verify QR scan

**G.G.KELLER, D.V.M., M.S., DACVR**  
**CHIEF OF VETERINARY SERVICES**

[www.ofa.org](http://www.ofa.org)

This electronic OFA certificate was generated on: 09/07/2023

This certification can be verified on the OFA website by entering the dog's registration number into the orange search box located at the top of the page or by scanning the QR code above.

If there are any errors on this certificate, please email [CORRECTIONS@OFFA.ORG](mailto:CORRECTIONS@OFFA.ORG) to request a correction.

Orthopedic Foundation for Animals, Inc.  
2300 E. Nifong Blvd.  
Columbia, MO 65201-3806

OFA website: [www.ofa.org](http://www.ofa.org)  
E-mail address: [ofa@offa.org](mailto:ofa@offa.org)  
Phone number: 573-442-0418  
Fax number: 573-875-5073



SportsVet Animal Medical Center  
1105 N. Dunlap Ave  
Savoy, IL 61874  
United States  
(217) 355-1442

GENERATED: 8/23/2023 7:33 AM

**Client Information**

Kristine Probst  
12524 N 300th St  
Wheeler, IL 62479  
(812) 639-9855

**Patient Information**

<u>Name</u>	Patsy	<u>Species</u>	Canine	<u>Weight</u>	0
<u>Sex</u>	Female	<u>Breed</u>	Golden Doodle	<u>Microchip</u>	
<u>Status</u>	Active	<u>DOB</u>	6/20/2021		
<u>Id</u>	44032	<u>Age</u>	2 years 2 months		
<u>Color</u>		<u>Tag</u>			

**Medical Chart from 1/1/2000 - 8/22/2023**

Service on 8/22/2023

8/22/2023 1:13 PM

Document

Specialist Report

### PennHIP Report

Referring Veterinarian: Dr Steve Jacobs	Clinic Name: SportsVet Animal Medical Center
Email: sportsvetamc@gmail.com	Clinic Address: 1105 N. Dunlap Savoy, IL 61874
	Phone:
	Fax:(217) 355-2508

### Patient Information

Client: PROBST, KRISTINE	Tattoo Num:
Patient Name: PATSY	Patient ID: 44032
Reg. Name: PATSY	Registration Num:
PennHIP Num: 192771	Microchip Num: 981020041626768
Species: Canine	Breed: GOLDDOODLE CROSS
Date of Birth: 04 Jun 2021	Age: 26 months
Sex: Female	Weight: 57 lbs/25.9 kgs
Date of Study: 21 Aug 2023	Date Submitted: 21 Aug 2023
Date of Report: 21 Aug 2023	

### Findings

Distraction Index (DI): Right DI = 0.54, Left DI = 0.47.  
 Osteoarthritis (OA): **No radiographic evidence of OA for either hip.**  
 Cavitation/Other Findings: No cavitation present.

### Interpretation

Distraction Index (DI): The laxity ranking is based on the hip with the greater laxity (larger DI). In this case the DI used is 0.54.  
 OA Risk Category: The DI is between 0.50 and 0.69. This patient is at moderate risk for hip OA.  
 Distraction Index Chart:



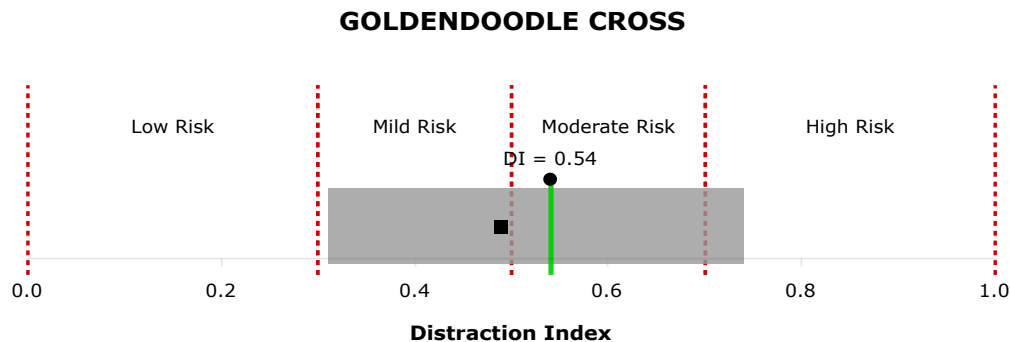

**BREED STATISTICS:** This interpretation is based on a cross-section of 3357 canine patients of the GOLDENDOODLE CROSS breed in the AIS PennHIP database. The gray strip represents the central 90% range of DIs (0.31 - 0.74) for the breed. The breed average DI is 0.49 (solid square). The patient DI is the solid circle (0.54).

**SUMMARY:** The degree of laxity (DI = 0.54) falls within the central 90% range of DIs for the breed. This amount of hip laxity places the hip at a moderate risk to develop hip OA. **No radiographic evidence of OA for either hip.**



**PennHIP Report**

Referring Veterinarian: Dr Steve Jacobs	Clinic Name: SportsVet Animal Medical Center
Email: sportsvetamc@gmail.com	Clinic Address: 1105 N. Dunlap Savoy, IL 61874
	Phone:
	Fax:(217) 355-2508

**Patient Information**

Client: PROBST, KRISTINE	Tattoo Num:
Patient Name: PATSY	Patient ID: 44032
Reg. Name: PATSY	Registration Num:
PennHIP Num: 192771	Microchip Num: 981020041626768
Species: Canine	Breed: GOLDENDOODLE CROSS
Date of Birth: 04 Jun 2021	Age: 26 months
Sex: Female	Weight: 57 lbs/25.9 kgs
Date of Study: 21 Aug 2023	Date Submitted: 21 Aug 2023
Date of Report: 21 Aug 2023	

**Findings**

Distraction Index (DI): Right DI = 0.54, Left DI = 0.47.
Osteoarthritis (OA): <b>No radiographic evidence of OA for either hip.</b>
Cavitation/Other Findings: No cavitation present.

**Interpretation**

Distraction Index (DI): The laxity ranking is based on the hip with the greater laxity (larger DI). In this case the DI used is 0.54.  
 OA Risk Category: The DI is between 0.50 and 0.69. This patient is at moderate risk for hip OA.  
 Distraction Index Chart:



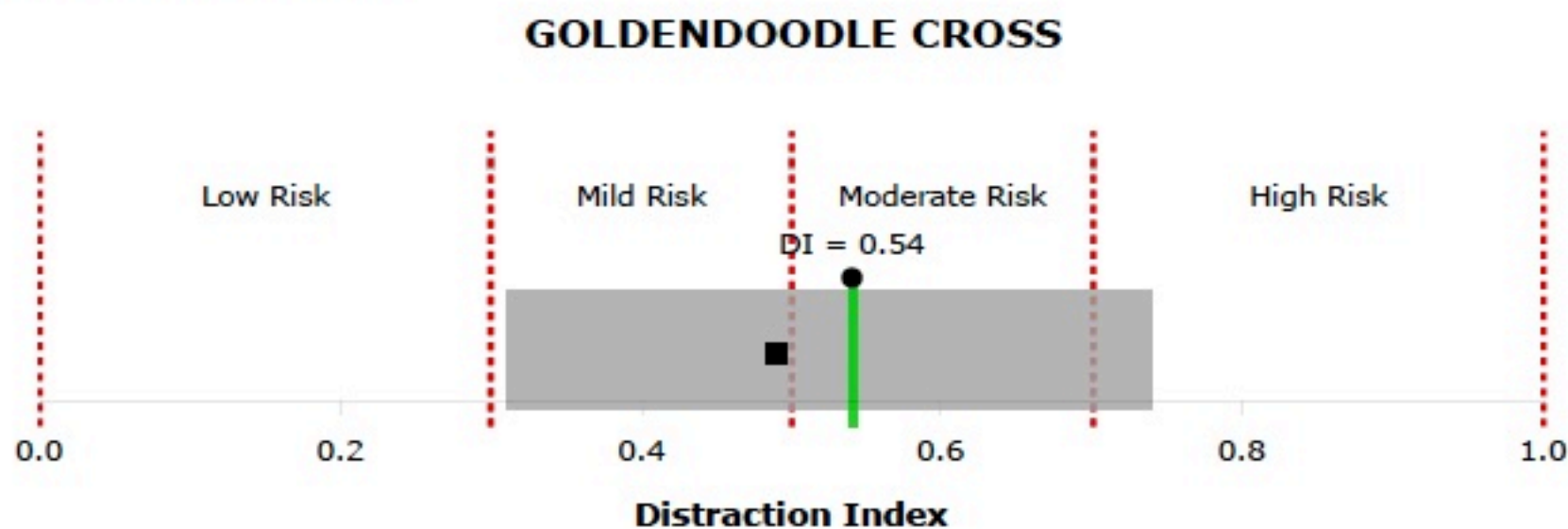

**BREED STATISTICS:** This interpretation is based on a cross-section of 3357 canine patients of the GOLDENDOODLE CROSS breed in the AIS PennHIP database. The gray strip represents the central 90% range of DIs (0.31 - 0.74) for the breed. The breed average DI is 0.49 (solid square). The patient DI is the solid circle (0.54).

**SUMMARY:** The degree of laxity (DI = 0.54) falls within the central 90% range of DIs for the breed. This amount of hip laxity places the hip at a moderate risk to develop hip OA. **No radiographic evidence of OA for either hip.**