



SportsVet Animal Medical Center
1105 N. Dunlap Ave
Savoy, IL 61874
United States
(217) 355-1442

GENERATED: 2/27/2023 2:06 PM

Client Information

Kristine Probst
12524 N 300th St
Wheeler, IL 62479
(812) 639-9855

Patient Information

<u>Name</u>	Jax	<u>Species</u>	Canine	<u>Weight</u>	0
<u>Sex</u>	Male	<u>Breed</u>	Golden Retriever	<u>Microchip</u>	NONE
<u>Status</u>	Active	<u>DOB</u>	2/11/2021		
<u>Id</u>	42645	<u>Age</u>	2 years		
<u>Color</u>	Red	<u>Tag</u>	NONE		

Medical Chart from 1/1/2000 - 2/26/2023

Service on 2/24/2023

2/25/2023 12:09 AM Document

Specialist Report

PennHIP Report

Referring Veterinarian: Dr Steve Jacobs	Clinic Name: SportsVet Animal Medical Center
Email: sportsvetamc@gmail.com	Clinic Address: 1105 N. Dunlap Savoy, IL 61874
	Phone: (217) 355-1442
	Fax: (217) 355-2508

Patient Information

Client: PROBST, KRISTINE	Tattoo Num:
Patient Name: GREEN MILLS ACTION JAXSON	Patient ID: 42645
Reg. Name: GREEN MILLS ACTION JAXSON	Registration Num: SS24832701
PennHIP Num: 185410	Microchip Num: 990000003166819
Species: Canine	Breed: GOLDEN RETRIEVER
Date of Birth: 11 Feb 2021	Age: 24 months
Sex: Male	Weight: 79.3 lbs/36 kgs
Date of Study: 22 Feb 2023	Date Submitted: 22 Feb 2023
Date of Report: 24 Feb 2023	

Findings

Distraction Index (DI): Right DI = 0.44, Left DI = 0.38.
Osteoarthritis (OA): No radiographic evidence of OA for either hip.
Cavitation/Other Findings: No cavitation present.

Interpretation

Distraction Index (DI): The laxity ranking is based on the hip with the greater laxity (larger DI). In this case the DI used is 0.44.

OA Risk Category: The DI is between 0.31 and 0.49. This patient is at mild risk for hip OA.

Distraction Index Chart:



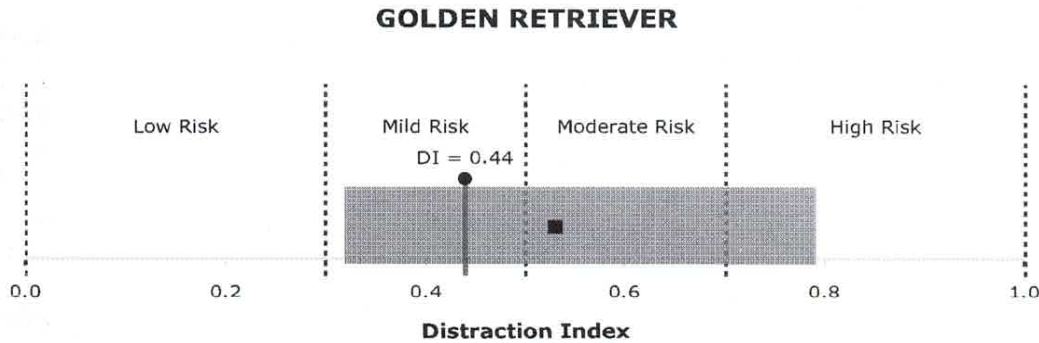

BREED STATISTICS: This interpretation is based on a cross-section of 25429 canine patients of the GOLDEN RETRIEVER breed in the AIS PennHIP database. The gray strip represents the central 90% range of DIs (0.32 - 0.79) for the breed. The breed average DI is 0.53 (solid square). The patient DI is the solid circle (0.44).

SUMMARY: The degree of laxity (DI = 0.44) falls within the central 90% range of DIs for the breed. This amount of hip laxity places the hip at a mild risk to develop hip OA. **No radiographic evidence of OA for either hip.**



SportsVet Animal Medical Center
1105 N. Dunlap Ave
Savoy, IL 61874
United States
(217) 355-1442

GENERATED: 4/24/2023 10:57 AM

Client Information

Kristine Probst
12524 N 300th St
Wheeler, IL 62479
(812) 639-9855

Patient Information

<u>Name</u>	Jax	<u>Species</u>	Canine	<u>Weight</u>	0
<u>Sex</u>	Male	<u>Breed</u>	Golden Retriever	<u>Microchip</u>	NONE
<u>Status</u>	Active	<u>DOB</u>	2/11/2021		
<u>Id</u>	42645	<u>Age</u>	2 years 2 months		
<u>Color</u>	Red	<u>Tag</u>	NONE		

Medical Chart from 1/1/2000 - 4/23/2023

Service on 3/13/2023

3/13/2023 12:17 PM Document Specialist Report
3/13/2023 12:17 PM Document Specialist Report

Orthopedic Foundation for Animals

Elbow Dysplasia Evaluation Report



A Not-for-Profit
Organization

GREEN MILLS ACTION JAXSON
registered name

SS24832701
registration no.

GOLDEN RETRIEVER
breed

M
sex

film/test/lab #

02/11/2021
date of birth

990000003166819
tattoo/microchip/DNA profile

24
age at evaluation in months

2435827
application number

GR-EL60123M24-C-VPI
O.F.A. NUMBER

03/06/2023
date of report

This number issued with the right to correct or
revoke by the Orthopedic Foundation for Animals.

Veterinarian

SPORTSVET ANIMAL MEDICAL CENTER
1105 N DUNLAP AVE
SAVOY IL 61874

Owner

KRISTINE PROBST
12524 N 300TH ST
WHEELER IL 62479

RADIOGRAPHIC EVALUATION OF PHENOTYPE WITH RESPECT TO ELBOW DYSPLASIA

ELBOW JOINTS -- FLEXED LATERAL VIEW

negative for elbow dysplasia L R

ELBOW DYSPLASIA

GRADE I L _____ R _____
GRADE II L _____ R _____
GRADE III L _____ R _____

RADIOGRAPHIC FINDINGS

degenerative joint disease (DJD) L _____ R _____
united anconeal process (UAP) L _____ R _____
fragmented coronoid process (FCP) L _____ R _____
osteochondrosis L _____ R _____

G.G. KELLER, DVM, MS, DACVR
CHIEF OF VETERINARY SERVICES

2300 E Nifong Blvd | Columbia MO 65201 | Phone (573) 442-0418 | Fax (573) 875-5073 | ofa@offa.org | www.ofa.org

Orthopedic Foundation for Animals
Hip Dysplasia Evaluation Report



A Not-for-Profit
Organization

GREEN MILLS ACTION JAXSON
registered name

SS24832701
registration no.

GOLDEN RETRIEVER
breed

M
sex

film/test/lab #

02/11/2021
date of birth

990000003166819
tattoo/microchip/DNA profile

24
age at evaluation in months

2435827
application number

GR-140452F24M-C-VPI
O.F.A. NUMBER

03/06/2023
date of report

This number issued with the right to correct or
revoke by the Orthopedic Foundation for Animals.

Veterinarian

SPORTSVET ANIMAL MEDICAL CENTER
1105 N DUNLAP AVE
SAVOY IL 61874

Owner

KRISTINE PROBST
12524 N 300TH ST
WHEELER IL 62479

RADIOGRAPHIC EVALUATION OF PELVIC PHENOTYPE WITH RESPECT TO HIP DYSPLASIA

_____ **EXCELLENT HIP JOINT CONFORMATION**
superior hip joint conformation as compared with
other individuals of the same breed and age

_____ **BORDERLINE HIP JOINT CONFORMATION**
marginal hip joint conformation of indeterminate
status with respect to hip dysplasia at this time --
Repeat study in six months

_____ **GOOD HIP JOINT CONFORMATION**
well formed hip joint conformation as compared
with other individuals of the same breed and age

_____ **MILD HIP DYSPLASIA**
radiographic evidence of minor dysplastic
changes of the hip joints

✓ _____ **FAIR HIP JOINT CONFORMATION**
minor irregularities of the hip joint conformation as
compared with other individuals of the same
breed and age

_____ **MODERATE HIP DYSPLASIA**
well defined radiographic evidence of dysplastic
changes of the hip joints

_____ **SEVERE HIP DYSPLASIA**
radiographic evidence of marked dysplastic
changes of the hip joints

RADIOGRAPHIC FINDINGS

- _____ subluxation
- _____ remodeling of femoral head/neck
- _____ osteoarthritis/degenerative joint disease
- _____ shallow acetabula
- _____ acetabular rim/edge change

- _____ unilateral pathology _____ left _____ right
- _____ transitional vertebra
- _____ spondylosis
- _____ panosteitis

G.G. KELLER, DVM, MS, DACVR
CHIEF OF VETERINARY SERVICES

2300 E Nifong Blvd | Columbia MO 65201 | Phone (573) 442-0418 | Fax (573) 875-5073 | ofa@ofa.org | www.ofa.org