

## PennHIP Report

Referring Veterinarian: Dr Steve Jacobs

Clinic Name: SportsVet Animal Medical Center

Email: sportsvetamc@gmail.com

Clinic Address: 1105 N. Dunlap  
Savoy, IL 61874

Phone: (217) 355-1442

Fax: (217) 355-2508

## Patient Information

Client: GOEBEL, JENNA

Tattoo Num:

Patient Name: OAKLEY RAE

Patient ID: 40861

Reg. Name: OAKLEY RAE

Registration Num: WS69408803

PennHIP Num: 179070

Microchip Num:

Species: Canine

Breed: BERNESE MOUNTAIN DOG

Date of Birth: 21 Aug 2020

Age: 25 months

Sex: Female

Weight: 77.2 lbs/35 kgs

Date of Study: 14 Sep 2022

Date Submitted: 14 Sep 2022

Date of Report: 15 Sep 2022

## Findings

Distraction Index (DI): Right DI = 0.30, Left DI = 0.27.

Osteoarthritis (OA): **No radiographic evidence of OA for either hip.**

Cavitation/Other Findings: No cavitation present.

## Interpretation

Distraction Index (DI): The laxity ranking is based on the hip with the greater laxity (larger DI). In this case the DI used is 0.30.

OA Risk Category: The DI is less than or equal to 0.30. This patient is at minimal risk for hip OA.

Distraction Index Chart:



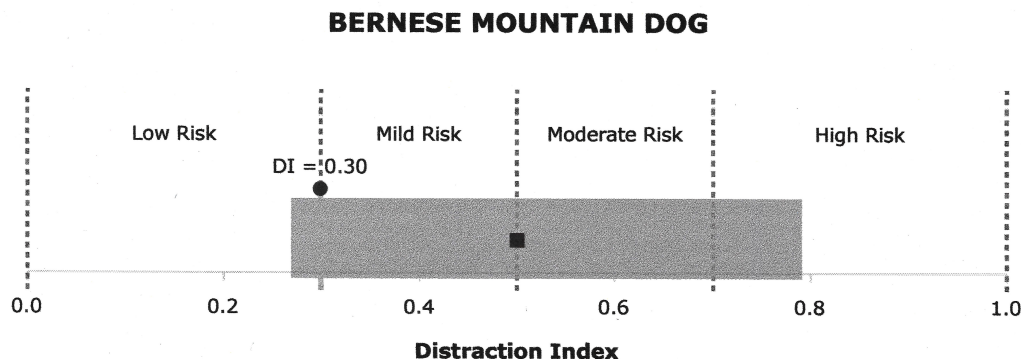

**BREED STATISTICS:** This interpretation is based on a cross-section of 3946 canine patients of the BERNESE MOUNTAIN DOG breed in the AIS PennHIP database. The gray strip represents the central 90% range of DIs (0.27 - 0.79) for the breed. The breed average DI is 0.50 (solid square). The patient DI is the solid circle (0.30).

**SUMMARY:** The degree of laxity (DI = 0.30) falls within the central 90% range of DIs for the breed. This amount of hip laxity places hip at a minimal risk to develop hip OA. **No radiographic evidence of OA for either hip.**